HISTOPATHOLOGIC DIAGNOSTIC OF THE CERVIX NEOPLASMA

DOINA IANCU¹, EDUARD CRAUCIUC^{1*}, OVIDIU TOMA², DRAGOS CRAUCIUC¹

Keywords: cervical cancer, histopathological examination, cytology.

Abstract. Establishing an early diagnostic of cervical cancer by histopathologic examination. 145 patients, who were hospitalized in "Elena Doamna" Clinical Hospital Iaşi, diagnosed and confirmed by cytological examination with different types of tumours of the cervix. The fragments obtained through cervix biopsies or resection pieces were fixed in buffered formalin, introduced in paraffin and processed by using the techniques of hematoxylin-cosin, van Gieson, trichromic Masson, Gomori for the fibers of reticulin. You can see a predominance of approximately 27% of the epidermoid unkeratinized carcinoma with big cells. From the 68 cases (46,9%) that were prior diagnosed with cervical cancer, only 23,52% of the cases confirmed microscopically the infection with endocervical adeno-carcinoma and undifferentiated malpighian carcinoma each. The histological examination is the only one that can establish in an untraumatic way and with minimum discomfort the diagnostic of certainty foe the cervical neoplasm.

INTRODUCTION

As a pathologic entity, cancer is defined through its essential properties: uncontrolled proliferation, invasion of the adjacent structures and capacity to colonize organs and tissues in the distance. There have been some other new features added subsequently like: monoclonality, genic instability, lack of differentiation, fast spontaneous evolution and progression.

Because some modern means of investigation like the histopathological examination have been introduced, this disease could be detected and diagnosed in more and more incipient stages, infraclinical or paraclinical, like intraepithelial cancer, microinvasive cancer and microcancer.

MATERIAL AND METHODS

As you can see from the data supplied by the specialized present literature, the histopathological examination represents the element of certainty in diagnosing the cervical cancer (2, 3, 4, 7). The fragments obtained through cervix biopsies or resection pieces were fixed in buffered formalin, introduced in paraffin and processed through the routine techniques used in the Laboratory of Pathologic Anatomy of the Clinical Hospital "Elena Doamna" Iași (hematoxylin-eosin, van Gieson, trichromic Masson, Gomori for the reticulin fibres).

The group for study was made of 145 patients who were hospitalized in the Clinical Hospital "Elena Doamna" Iaşi, diagnoses and confirmed by the cytological examination with different types of cervical tumours.

The cases were labelled according to the international nomenclature (TBS), which goes to a more reduced degree of correspondence with Babeş-Papanicolaou classification. Our material had a predominance of epidermoid carcinomas (malpighian or with squamous cells), adeno-carcinomas . Our results are very close to those in the specialized literature that mentions the percentage of the adeno-carcinomas between 6 and 10% (10, 11).

RESULTS AND DISCUSSIONS

We can state there have been remarkable progresses done in the last decades concerning the cervical neoplasm prophylaxis and early diagnostic. This is basically due to the generalization of cytological examination in the process of prophylactic screening, so due to a national screening politics (Guest and col.1996). The cytological examination fundamentally changed the technique of detecting the cervical cancer due to its simplicity and accuracy and planned it as large mass actions (6, 8, 12).

The elements that have a checked prognostic value for the cervical cancer are (4):

- ➤ the clinical stage of the disease (pre-therapeutic evaluation);
- the real stage of the disease (post-therapeutic evaluation with the help of the histopathological examination of the operated piece);

- radiosensitivity of the tumour(pre and post-therapeutic evaluation);
- macroscopic structure of the tumour (post-therapeutic evaluation);
- > ganglion invasion (most of the cases are appreciated only post-therapeutically);
- the urologic lesions associated with and caused by the presence of cancer (pretherapeutic evaluation).

As professor Chiricuță underlines (1983) the special merits of the cytological examination are these:

- it is a simple and fast method, with minimum of discomfort, untraumatic, offering the possibility for any general practitioner or even any average member of the medical staff to perform it;
- the results can be communicated very fast;
- it has a low cost;
- it has a large accessibility that is superior to any other method;
- it has an almost unlimited applicability and can include the entire population at risk;
- it detects the disease at very early stages, including all the forms of pre-clinic cancer, and also the pre-neoplasic lesions (CIN I and CIN 2) that allow a primary prophylaxis if treated right.

For the first time in oncology, after an intensive application of the cytological examination, some countries were proud to announce that the percentage of the cases detected in a pre-invasive stage was a lot bigger than the percentage of the cases discovered in the invasive stage, most of these also being in more incipient stages, too, that are highly curable. The percentage of cancer detection for the people who have been investigated previously through a cytological examination is 3-6%, 2-4% of which are CIS stages (1, 5, 9).

In the present study we detected the following anatomo-pathologic forms by using the histological examination of the exeresis piece: 58 cases of carcinoma, 17 cases of adenocarcinoma, 2 cases of mixed tumours, with these varieties:

Histological type	n	%
Epidermoid unkeratinized carcinoma with big cells	39	26,90%
Unkeratinized carcinoma with small cells	12	8,28%
Undifferentiated carcinoma	7	4,83%
Adenocarcinoma with clear cells	8	5,52%
Mucoid adenocarcinoma	9	6,21%
Mixed tumours	2	1,38%
Previously stated	68	46,90%

The other 68 cases (46,90%) that were previously mentioned according to the microscopic shape of the tumour were :

- endocervical adenocarcinoma 16 cases(23,52%);
- exocervical adenocarcinoma 8 cases(11,76%);
- malpighian undifferentiated carcinoma 16 cases(23,52%);
- malpighian weakly differentiated carcinoma 12 cases (17,64%);
- malpighian moderately differentiated carcinoma -7 cases(10,29%);

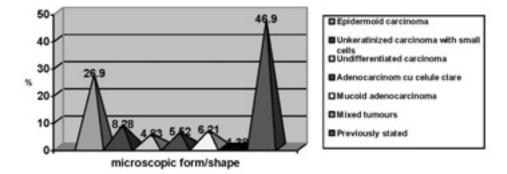

malpighian well differentiated carcinoma - 9 cases (13,23%).

Fig. 1. Repartition of cases according to the microscopic form of the tumour

The other 68 cases (46,90%) that were previously mentioned according to the microscopic shape of the tumour were :

- endocervical adenocarcinoma 16 cases(23,52%);
- exocervical adenocarcinoma 8 cases(11,76%);
- malpighian undifferentiated carcinoma 16 cases(23,52%);
- malpighian weakly differentiated carcinoma 12 cases (17,64%);
- malpighian moderately differentiated carcinoma -7 cases(10,29%);
- malpighian well differentiated carcinoma 9 cases (13,23%).

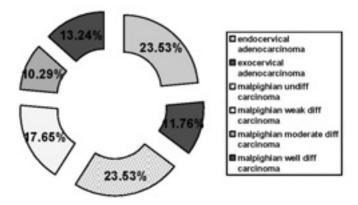

Fig.2. Repartition of previously mentioned cases according to the microscopic shape of the tumour

Anatomopathologic types and forms that were spotted by the microscope

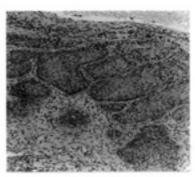

Fig. 3 Microinvasive carcinoma

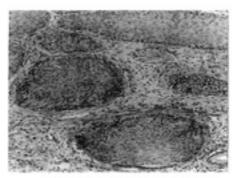

Fig 4 Microinvasive carcinoma; endocervical gland with normal aspect (right, low)

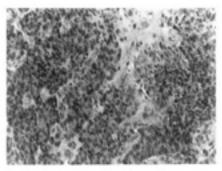

Fig. 5 Undifferentiated carcinoma with small cells

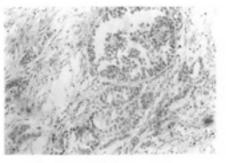

Fig. 6 Cervical adenocarcinoma

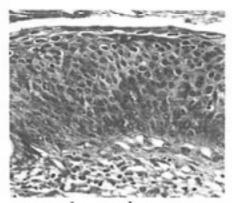

Fig. 7 Preinvasive Cancer - microscopic image

CONCLUSIONS

The contribution that can be brought by the cytological examination in finding the cervical cancer in curable stages remains for the moment the most valuable intermediary stage towards the diagnostic of certainty.

Due to its unlimited applicability for mass actions it has become the main method of detecting the cervical cancer for big groups of population.

REFERENCES

Austin RM: Managing risk in gynecologic cytology: reactive and unsatisfactory smears. Cancer, 1997, 81(3): 137-138. Chiriță I., Rișcă M, 1983: Cervical cancer. Proca E(ed). În Treaty of surgical pathology (vol7) Ed Med București, pp 214-227.

Crauciuc E., Pricop Fl., Masheh O., 1999: The value of the cytological examinations in the diagnostic of cervical cancer. Br J Fam Plann (ed. Lb. Rom.), 4(1): 3-5.

Graflund M., Sorbe B., Hussein A., Bryne M., Karlsson M., 2002: The prognostic value of histopathologic grading parameters and microvessel density in patients with early squamous cell carcinoma of the uterine cervix, Internat J Gynec Cancer, 12: 1-32.

Gurbuz A., Karateke B., Kabaca C., Kir G., 2005: Atypical glandular cells: improvement in cytohistologic correlation by the 2001 Bethesda system, Internat J Gynec Cancer, 15(5): 903.

Hall S., Lorincz A., Shah F., 1996: Human papillomavirus DNA detection in cervical specimens by hibrid capture: correlation with cytologic and histologic diagnoses of squamous intraepithelial lesions of the cervix. Gynec Oncol, 62(2): 353-359.

Herrero R., Schiffman Mh., Bratti C., 1997: Design and methods of a population-based natural history study of cervical neoplasia in a rural province of Costa Rica: the Guanacaste Project. Rev Panam De Salud Publica, 1(5): 362-75.

Jordan L.B., Abdul-Kader M., Al-Nafussi A., 2001: Uterine serous papillary carcinoma: Histopathologic changes within the female genital tract, Internat J Gynec Cancer, 11: 4-283.

Mitchell H., Hocking J., Saville M., 2006: Temporal characteristics of laboratory screening errors in cervical cytology. Victorian Cytology Service, Carlton South, Acta Cytol, 50(5): 492-498.

Park T.K., Kim S.N., Kwon J.Y., Mo H.J., 2001: Postoperative adjuvant therapy in early invasive cervical cancer patients with histopathologic high-risk factors, Internat J Gynecol Cancer, 11(6): 475.

Weinrich S., Coker A.L., 1995: Predictors of Pap smears screening in socio-economically disadvantage elderly women. J Am Ger Soc, 43(3), 267-270.

Wied G.L., Keebler M., 1992: Compendium on Diagnostic Cytology. Techniques for the collection and preparation of cytologic specimens from the female reproductive tract. 7th Ed. Tutorials of Cytology, Chicago, Illinois, 35-39.

¹ "Gr.T.Popa" University of Medicine and Pharmacy, Iasi, Romania

"Elena Doamna" Iaşi Clinical Hospital ² "Alexandru Ioan Cuza" University, Iasi, Romania

*crauciuc@yahoo.com

Analele Științifice ale Universității "Alexandru Ioan Cuza", Secțiunea Genetică și Biologie Moleculară, TOM XI, 2010